Median Suspensory Ligament

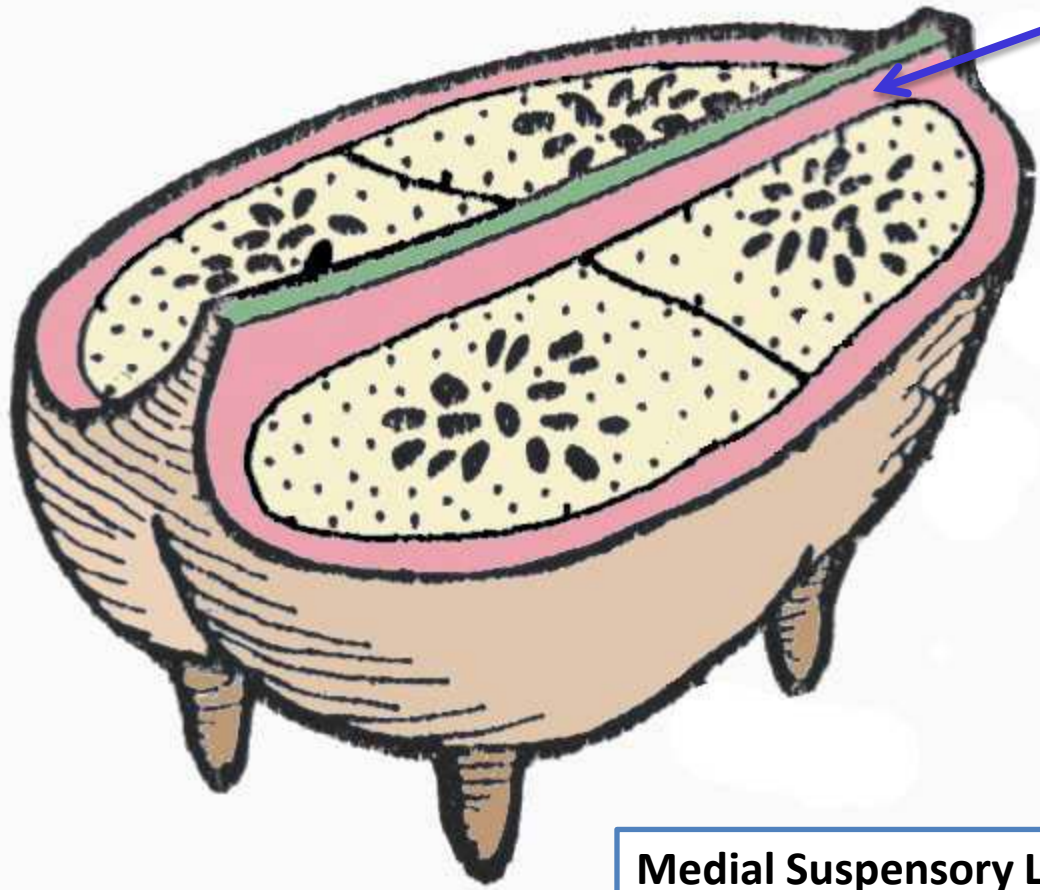

Medial Suspensory Ligament

Lateral Suspensory Ligament



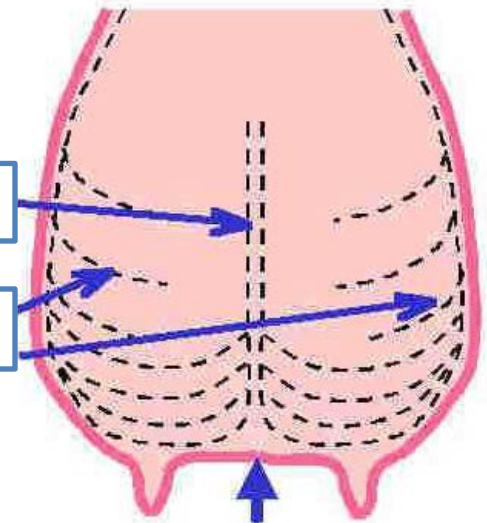

Intermammary Groove



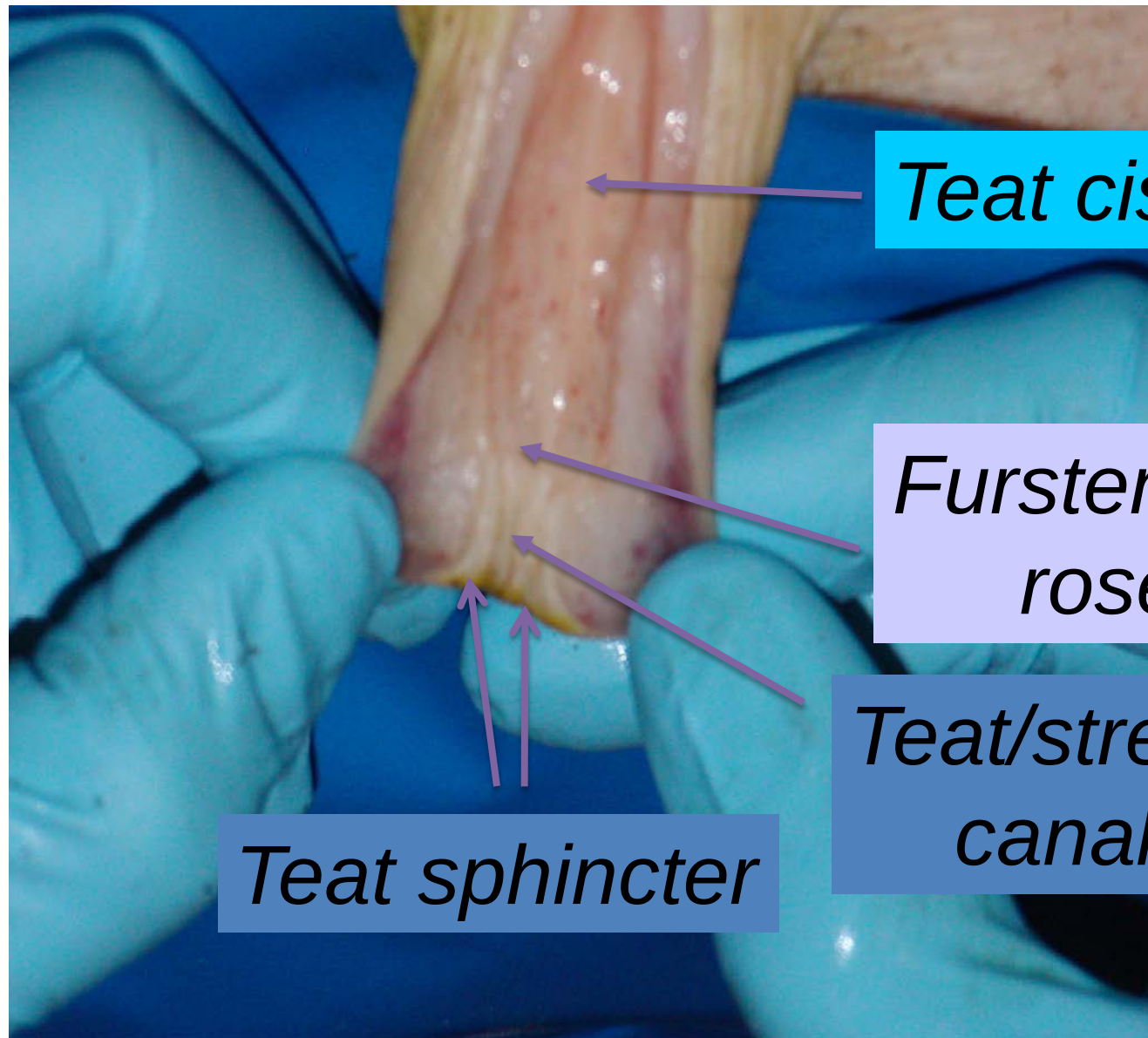

Teat cistern

*Furstenberg's
rosette*

*Teat/streak
canal*

Teat sphincter

Schematic of udder anatomy

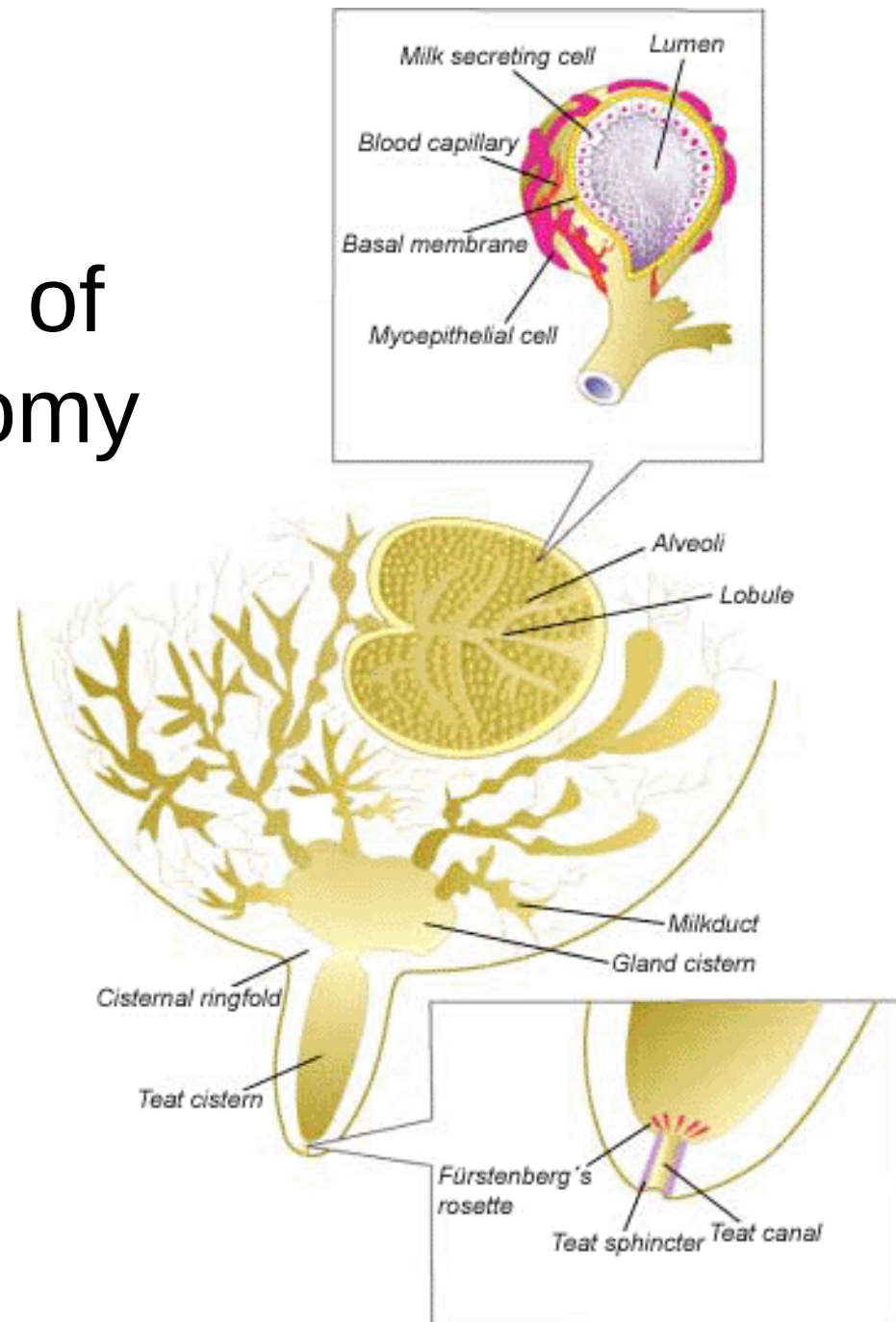

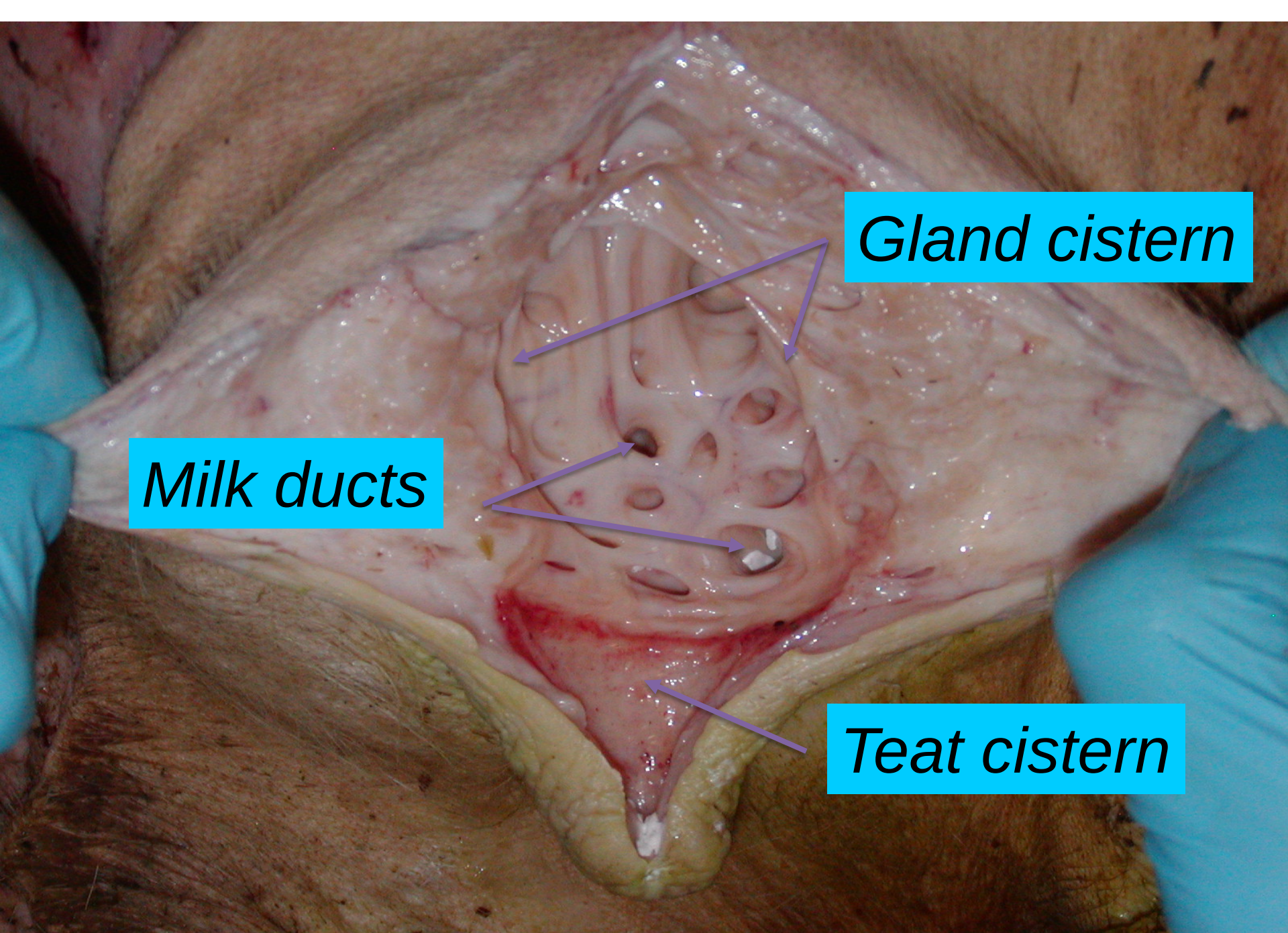

Gland cistern

Milk ducts

Teat cistern



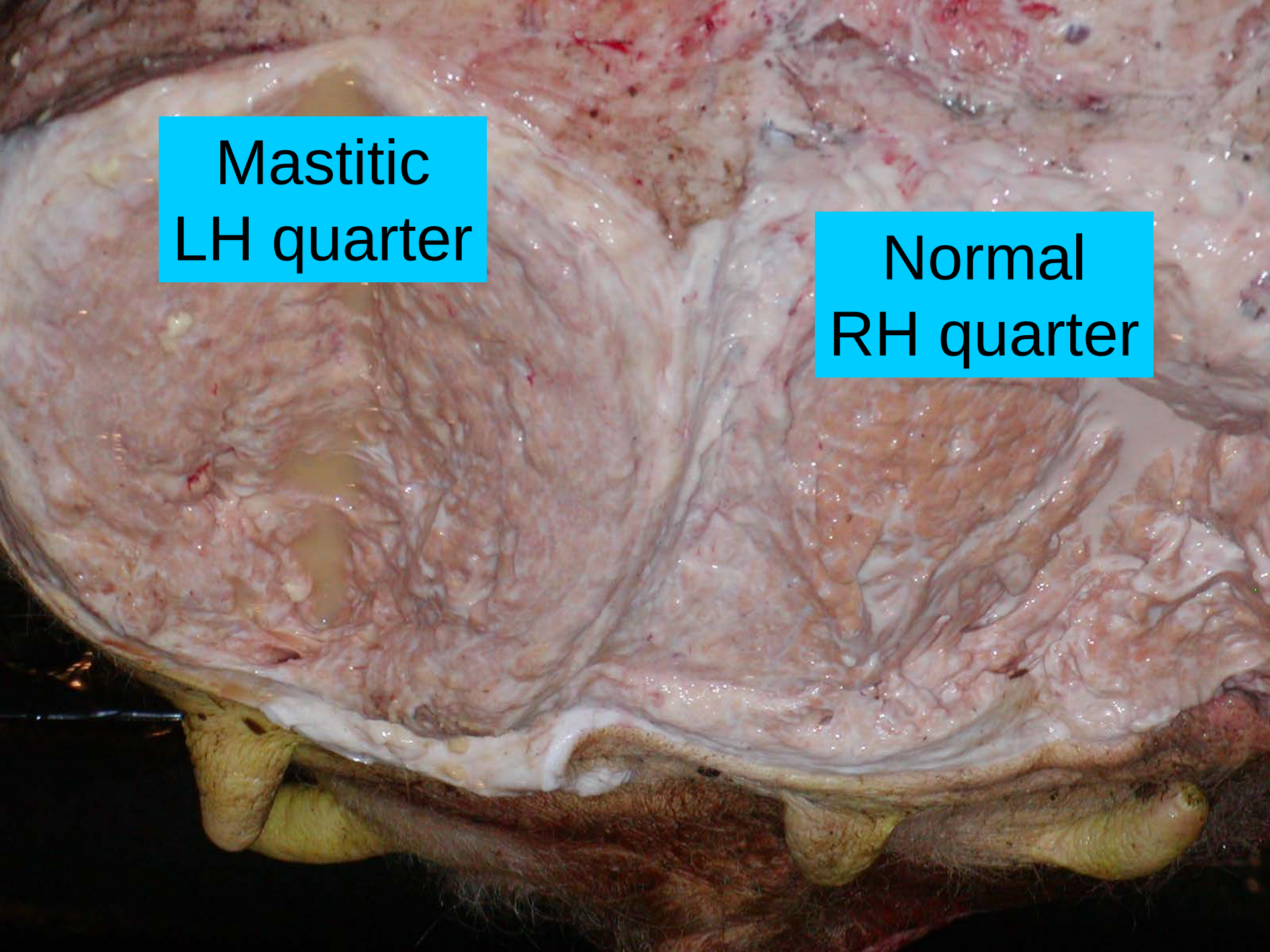

Mastitic
LH quarter

Normal
RH quarter