Ligamento suspensorio medio



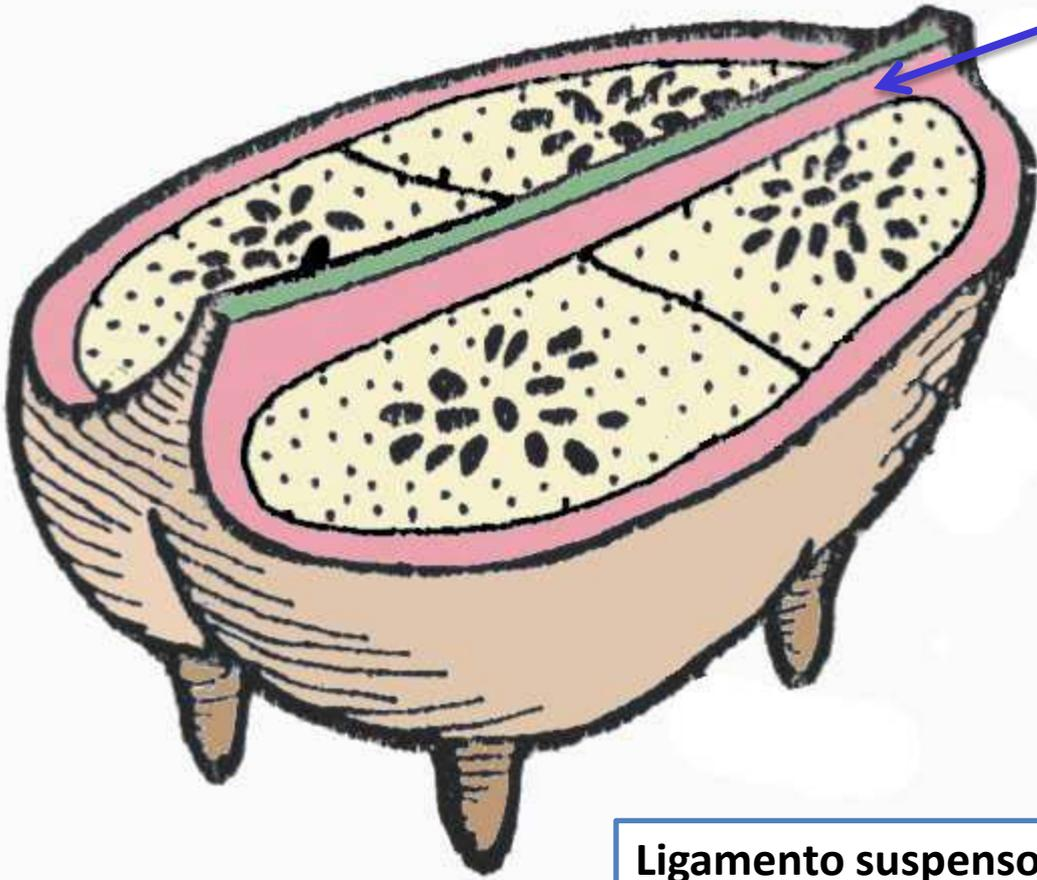

Ligamento suspensorio medio

Ligamento suspensorio lateral



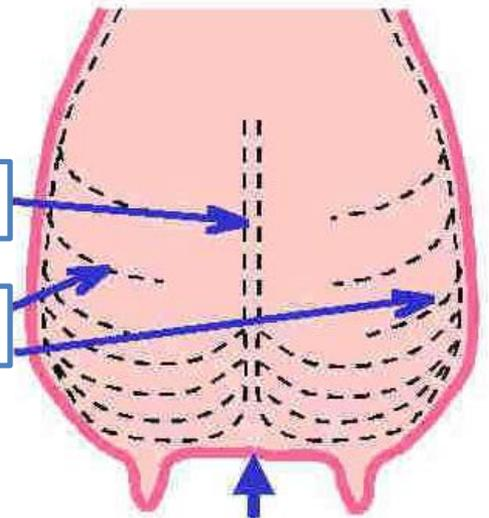

Surco intermamario

**Cisterna de la glándula**

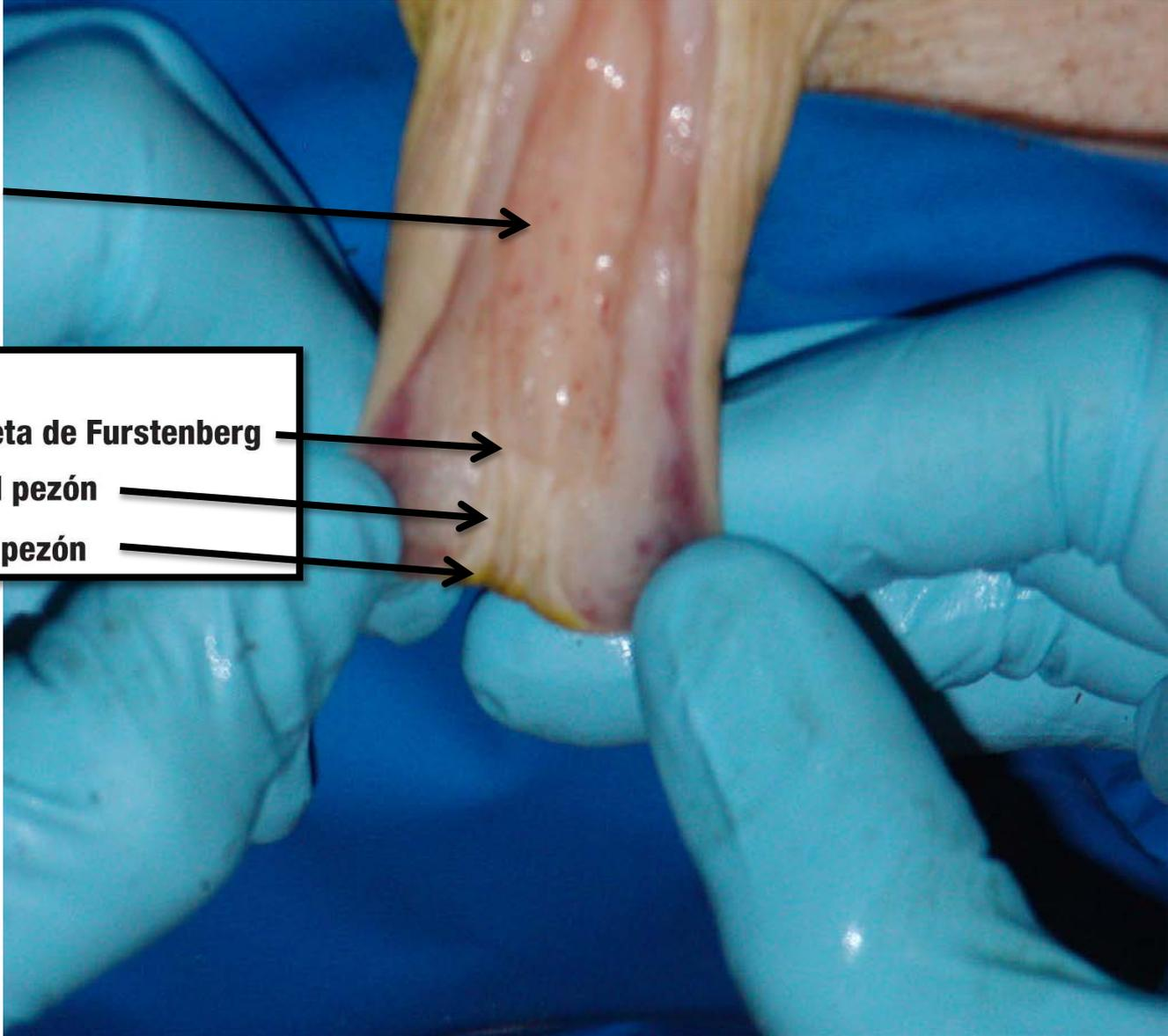

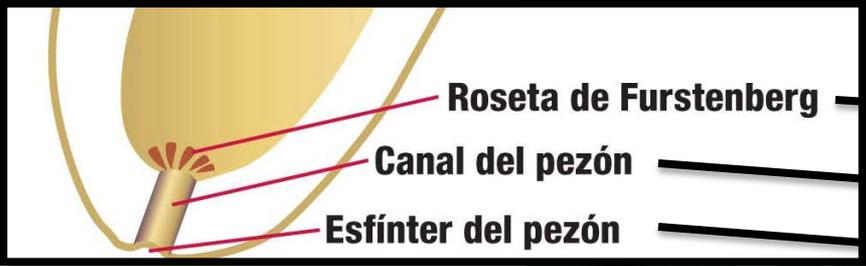

**Roseta de Furstenberg**

**Canal del pezón**

**Esfínter del pezón**

# ESQUEMA DE ESTRUCTURAS SECRETORAS Y COLECTORAS DE LECHE





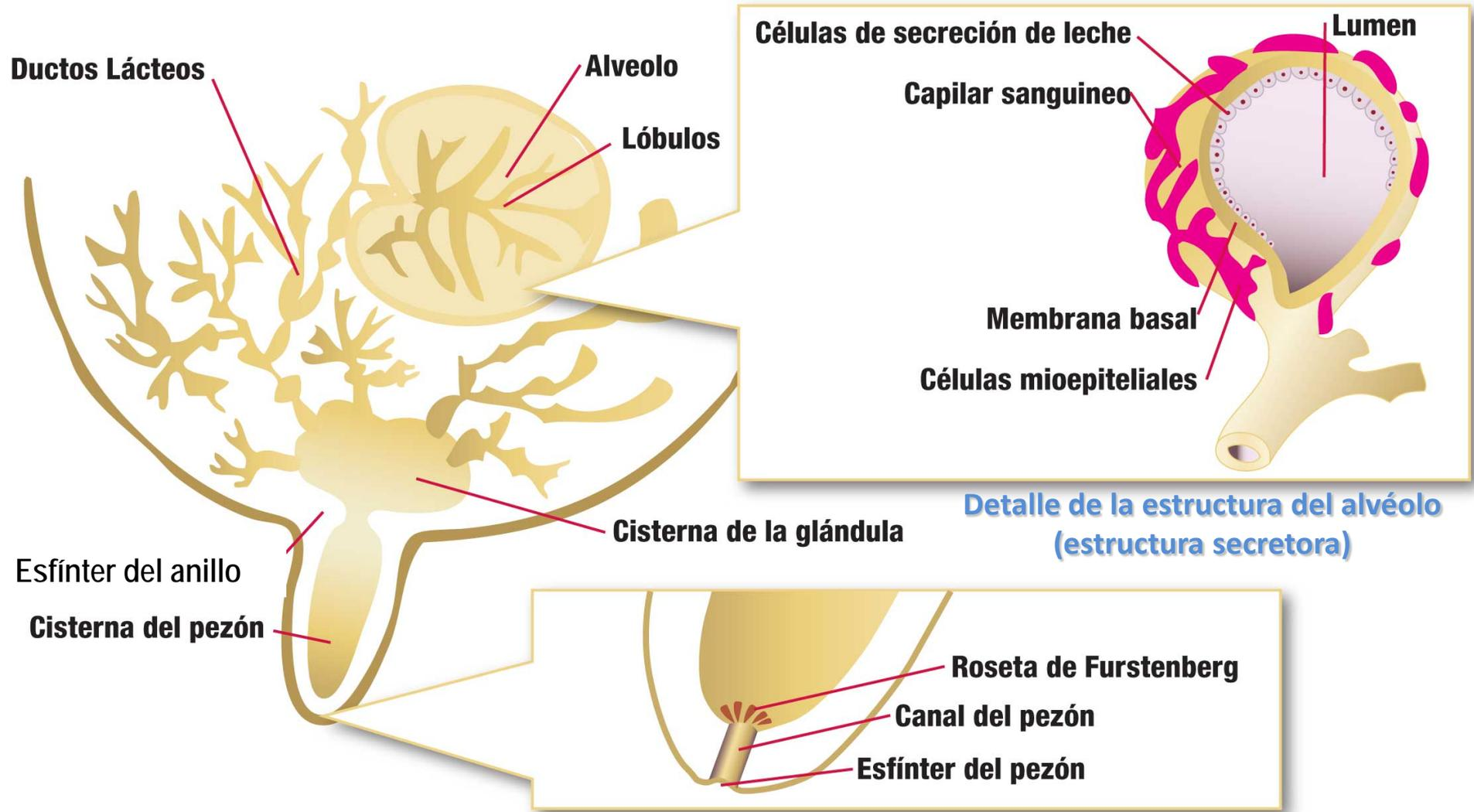

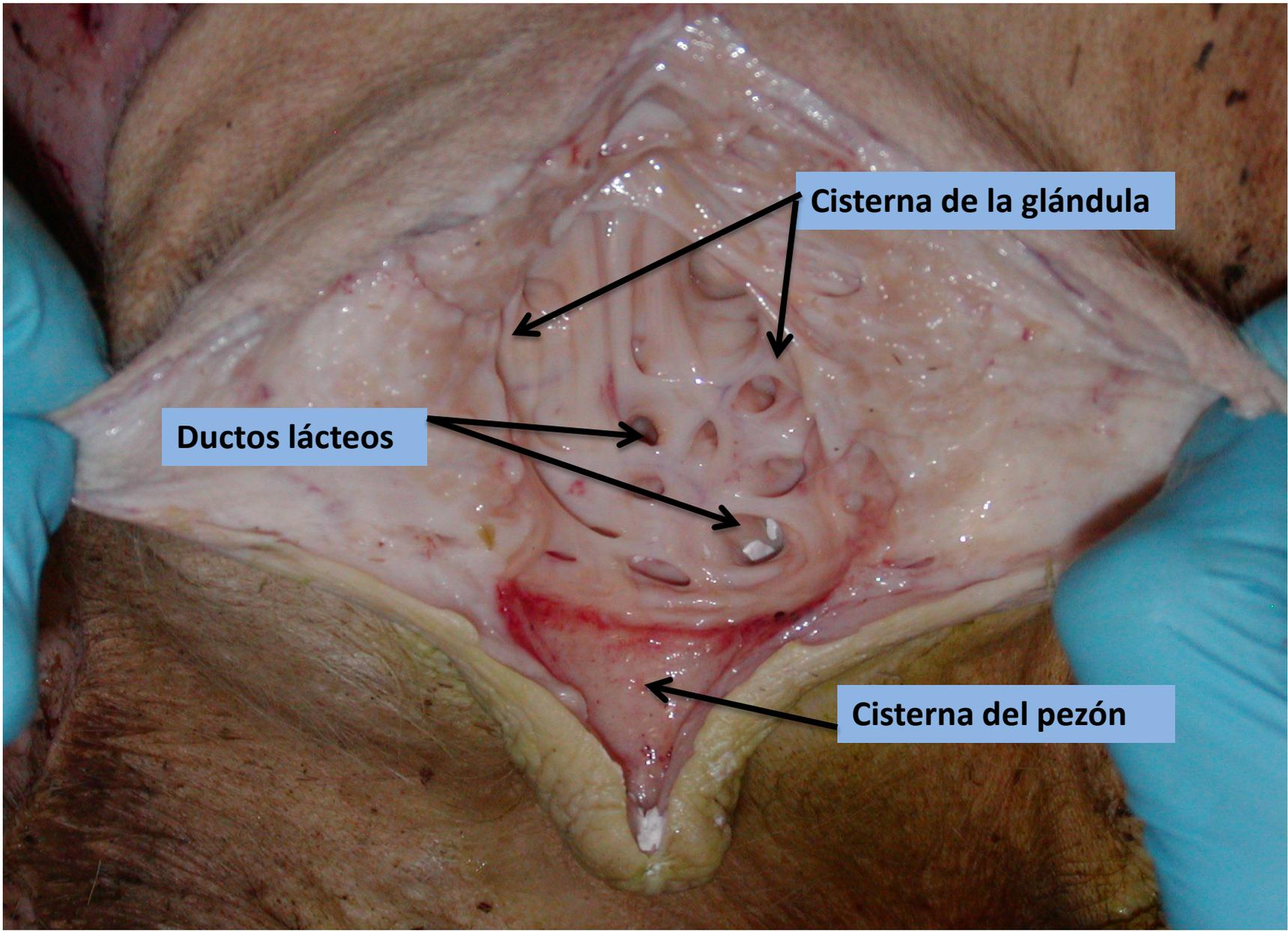

**Cisterna de la glándula**

**Ductos lácteos**

**Cisterna del pezón**

**Cuarto con mastitis**

**Cuarto sin mastitis**

